



Mucoid cyst compression of the tibiofibular articulation top than a case report and literature review

Aziz.Mortaji, Khalid.Koulali and Farid.Galua

Orthopaedic Trauma Service, Military Hospital, Marrakech, Morocco.

ARTICLE INFO

Article history:

Received: 22 October 2014;

Received in revised form:

25 November 2014;

Accepted: 6 December 2014;

Keywords

Mucoid cysts,

Tibiofibular joint top,

Superficial peroneal nerve.

ABSTRACT

Mucoid cysts tibiofibular joint top (TFS) is a rare cause of nerve compression at the knee. We report the observation of a soldier of 46 years, who presented with painful swelling sitting at the top of the anterolateral aspect of the left leg third with peroneal neuralgia, lasting for four months. Clinical examination revealed an oval mass, deep, sensitive, poorly demarcated sitting on top of the anterolateral compartment of the right leg third. Ultrasound and magnetic resonance imaging (MRI) of the knee revealed an intramuscular myxoid cyst Depond joint superior tibiofibular. Electromyogram (EMG) was in favor of an invasion of the superficial peroneal nerve. A biopsy excision of the lesion was performed. Pathological examination confirmed the diagnosis of a mucoid cyst. The evolution is marked by the complete disappearance of pain, recovery of normal sensitivity and lack of recurrence after a year of decline.

© 2014 Elixir All rights reserved.

Introduction

The compressive mucoid cyst tibiofibular joint top is a disease rarely reported in the literature. The authors report a case of a mucoid cyst TFS superficial peroneal nerve compression joint with literature review.

Observation

46 year old patient, active military, no particular history, who presented with painful swelling sitting at the top of the anterolateral aspect of the left leg third with radiating paresthesia on the anterior lateral surface of the leg up the dorsal aspect of the left foot, lasting for four months with no notion of trauma. Locally we fingered an oval mass, deep, sensitive, poorly demarcated sitting on top of the anterolateral compartment of the right leg third with a positive Tinel sign and hypoesthesia of the territory of the superficial peroneal nerve. The standard radiology showed no bone lesions. Ultrasound highlighted cystic lesion multiloculée at the anterolateral aspect of the upper third of the leg. The MRI showed a liquid formation up to the lower part of the joint and proximal tibiofibular which extended distally into the lodge fibular muscles. The training was hypointense T1 (Figure 1) and T2 hyperintensity (Figure 2). Electromyogram was in favor of an invasion of the superficial peroneal nerve. A biopsy excision of the lesion was performed. The Surroundings was anterior external transmuscular focused on the tumor in front of the superficial peroneal nerve (Figure 3). Exploration multiloculée showed cyst formation, taking original TFS at the joint, to the content and viscous mucoid intramuscular fibular development. Complete excision of the cyst was associated with excision and ligation of its neck at the TFS joint. Pathological examination was in favor of a mucoid cyst with fibro-hyaline wall bordered by a thick coating endothéliforme. Postoperatively, the patient resumed its activities in a normal way with pain relief and recovery of normal sensitivity. A 1 year follow-up, there was no evidence of any recurrence.

Discussion

Mucoid cysts at the expense of joint TFS intramuscular and compressing the superficial peroneal nerve were rarely reported.

They are found often described in a series reporting their locations in intra and extra-neural [1]. The pathogenesis of mucoid cyst is controversial and several theories have been proposed [2]. The synovial origin, the most commonly accepted, attributes the cyst with joint synovial herniation. It can explain the volatility of the volume of certain cysts and progressive distal migration. The trauma may explain the appearance of cysts offset an intraosseous hematoma, intramuscular or intra-neural without identifiable joint channel. The tumor origin was primarily raised for intra-neural cysts on the basis of a cystic degeneration of certain schwannomas. Finally, based on a degenerative slime fibroblast metaplasia of some periarticular tissues or embryonic synovial residues can be grafted on any other origin. So it would be an entanglement of several theories [3]. The cyst expands at varying speeds, it comes and compresses the surrounding elements and even give real intraosseous gaps. An intimate bond with an articular branch of the peroneal nerve could, as was described Parkes and Pazzaglia, result in fusion of the cyst wall with épinerve and passage of mucoid material intra-neural. The intraneural location of the cyst was most frequently reported by the authors [4,5,6]

All locations have been described in the anterior tibial muscle, between the tibialis anterior and extensor digitorum longus, between extensor hallucis longus and extensor digitorum longus, at the peroneus longus muscle and the muscle soleus [7]. At the level of muscle lodge, the cyst may be giving a compression compartment syndrome at minimum (anterior or external) with dysesthesia and muscle weakness up to a real paralysis by direct extrinsic compression of the common peroneal nerve or of one of its branches. [8] As in our case, a compartment syndrome in the anterior tibial compartment or at the lodge of the peroneal muscles, may occur with exertion. [9] The clinical diagnosis is not always obvious. Indeed, the cyst may be small intramuscular and completely non-palpable size and it is sometimes a feeling of muscle strength that real well limited swelling. Plain radiography is often negative, however arthrography of TFS more articulation or less coupled to the scanner can show a relationship (with a thin stalk) between the

cyst and the joint. The opacification of the cyst mucoïd is often late and sometimes requiring partial snapshots delayed. [10]



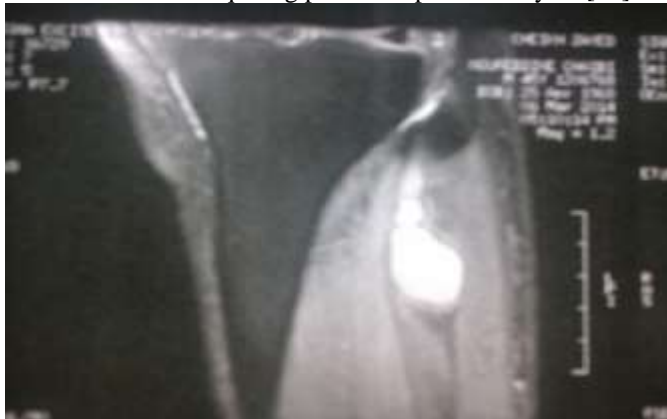

Figure 1: Cross-sectional weighted T1 MRI showing a multi-celled training, signal hypointense



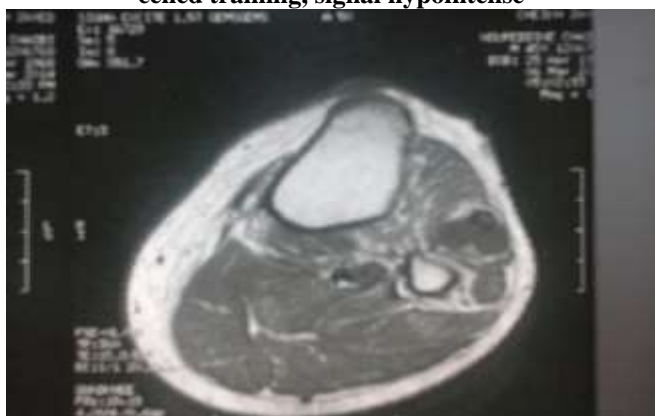

Figure 2: MRI T2-weighted coronal section showing a hyperintense lesion



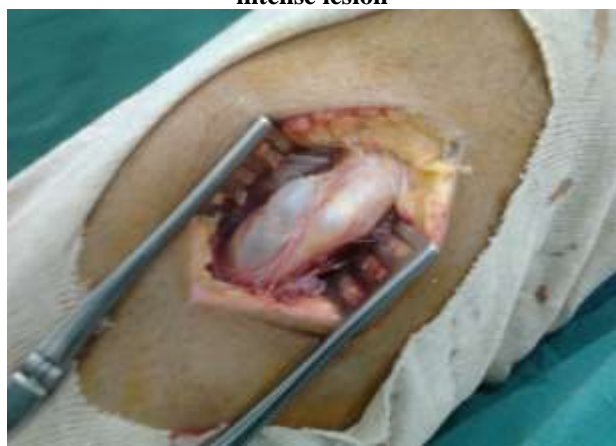

Figure 3: showing dissection and resection mucoïd cyst compressing the superficial branch of SPE.

Ultrasound is a good noninvasive initial review recognizing the cystic nature of the swelling. MRI is critical, intramuscular location of the cyst is demonstrated and the relationship with the adjacent structures. The appearance iso or hypointense T1 and T2 hyperintense reported by several authors [4,5, 7, 9,10] is not specific. The differential diagnosis with benign or malignant tumor of the soft parts can be installed and justified. The

excision of the cyst should be complete resection and ligation of the neck at the end to avoid any recurrence. Dissection between the cyst wall and the muscle fibers is sometimes difficult while the distal junction with the muscle fascia is easily identifiable. We believe that there is no room for gestures such as minimum needle aspiration reported by some authors [4, 6]. If intraneural location, several authors now agree to conduct a flattening of the cyst by a longitudinal incision of the nerve under a microscope. This gesture is associated with a ligation collar sacrificing sensitive articular branch of the peroneal nerve to prevent recurrence [1, 2, 5, 6,9].

Conclusion

Mucoïd cysts TFS joint are rarely due to a compression syndrome of the superficial peroneal nerve. MRI plays an important role in the diagnosis. A well-conducted surgical treatment gives good results.

Competing interests

The authors declare that they have no conflicts of interest related to this article.

Authors' contributions

All authors contributed to this work. All authors also report having read and approved the final manuscript.

References

1. Pazzaglia EU, Pedrotti L, Finardi E. Kyste synovial intraneurales du nerf sciatique poplité externe. *Acta Orthop Belg* 1989; 55(2):253-6. PMID:2801091
2. J. Malghem, B. Vande Berg, F. Lecouvet, Ch. Lebon, B. Maldague. atypical ganglion cysts. *JBR-BTR*, 2002, 85(1): 34-42. PMID:11939220
3. J. Rezzouk *, A. Durandea. Compression nerveuse par pseudo-kyste mucoïde : à propos de 23 cas. *Revue de chirurgie orthopédique*. 2004,90(2), 143-146. PMID:15107702
4. Muckart RD. Compression of the common peroneal nerve by intramuscular ganglion from the superior tibio-fibular joint. *J Bone Joint Surg* 1976; 58(2):241-4. PMID:932088
5. Gayet LE, Morand F, Goujon JM, Pries P, Clarac JP. Compression du nerf sciatique poplité externe par un kyste synovial chez un enfant de 7 ans. *Rev Chir Orthop* 1996; 82(8):762-6. PMID: 9097864
6. Bianchi S, Abdelwaheb IF, Kenan S, Swass A, Ricci G, Palomba G. Intramuscular ganglia arising from the superior tibiofibular joint: CT and MR evaluation. *Skelet Radiol* 1995; 24(4):253-6. PMID:7644935
7. De Schrijver F, Simon JP, De Smet L, Fabry G. Ganglia of the superior tibiofibular joint: report of three cases and review of the literature. *Acta Orthop Belg* 1998; 64(2):233-41. PMID: 9689767
8. Jerome D, McKendry R. Synovial cyst of the tibiofibular joint. *J Rheum* 2000; 27(4):1096-8. PMID:10782844
9. A. Ben Lassoued, M. Bahri, W. Mkhini, R. Oufares, Z. Guir. kyste mucoïde intramusculaire de l'articulation tibio-fibulaire supérieure. *Tun Orthop* 2008, 1(1) :92-94.
10. DANA J, MCKENDRY R : Synovial cyst of the proximal tibio-fibular joint. *J Rheumatol*, 2000, 27(4), 1096-1098. PMID: 10782844