Ousmane Nago Dembele et al./ Elixir Urology 96 (2016) 41877-41878

Available online at www.elixirpublishers.com (Elixir International Journal)



Elixir urology 96 (2016) 41877-41878

## Gallstone Complications after an Enterocystoplasty Cystoprostatectomy Bladder Tumor

Ousmane Nago Dembele<sup>\*</sup>, Ali Beddouch, Hamade Moutih, Hachem Elsayegh, Ali Iken, Lounis Benslimane, Yassine Nouini

Department of Urology, Chu Ibn Sina, Rabat Morocco.

ARTICLE INFO
Article history:
Received: 8 June 2016;
Received in revised form:
24 July 2016;
Accepted: 29 July 2016;

## ABSTRACT

We report the case of a gallstone complications of enterocystoplasty in a former tobacco weaned aged 70 years. He received a surgical extraction of stone.

© 2016 Elixir All rights reserved.

## Keywords

Gallstone, Tobacco, Enterocystoplasty.

## Introduction

Observation

We report the case of Mr. FL aged 60, former smoking with 15 packs / year weaned ago 30 years, no particular medical history who underwent total cystoprostatectomy bladder tumor infiltrating the muscle 14 years ago enterocystoplasty with it.

The patient underwent a ureterovesical ureteral anastomosis in Y of the right ureter on the left

The histological findings of the surgical specimen was for a  $\ensuremath{\text{PT2N0M0}}$  .

The postoperative course was uneventful with good clinical outcome

The patient was received in consultation there is a month for sensation of pelvic heaviness, without notion of urinary frequency, urination or burns, all operating in a context of apyrexia and conservation condition

A clinical examination palpation of the mass in umbilical region

A cyto- bacteriological examination of urine realized highlighted PROTEUS RETTGERIE sensitive to Amoxicillin + Clavulanic acid combination

Abdominopelvic CT objectified an néovésicale mégalithiase queleques with small stones.

The patient underwent a bladder size cystolithotomie by extraction with a huge computing



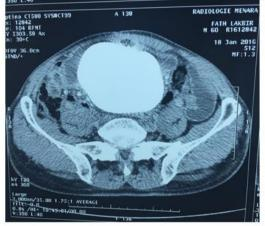

Figure 1. CT abdomen and showing huge stones of enterocystoplasty.



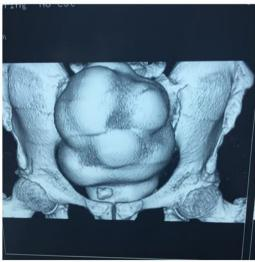

Figure 2. CT reconstruction image showing a huge stones of entercystoplastie.

41877



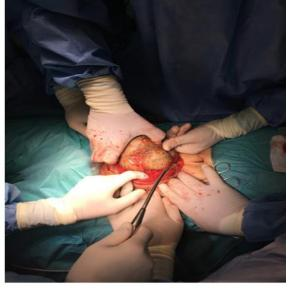

Figure 3. Entérocystolithotomie the operating room.



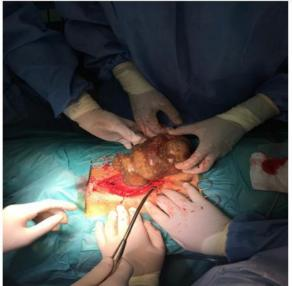

Figure 4. Lithiasis removed from the enterocystoplasty.



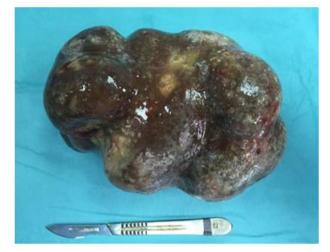

Figure 5. Exhibition of gallstone after surgical extraction.