



Leiomyoma of the Urethra

Bakloul foudad, T.Karmouni, K.El-Khadir, A.Koutani and A.Ibn-Attaya

Service d'Urologie B, CHU Ibn-Sina.

Urology B Ibn Sina Hospital Rabat, Morocco.

ARTICLE INFO

Article history:

Received: 12 September 2016;

Received in revised form:

10 October 2016;

Accepted: 12 October 2016;

Keywords

Leiomyoma,

Urinary incontinence,

Patulous urethra.

ABSTRACT

Leiomyoma of the urethra is a rare benign tumor composed of smooth muscle tissue often overlooked by most practitioners. This tumor results in a variety of clinical signs, diagnosis is histological. This pathology can generates significant repercussions on the social life of the patient.

© 2016 Elixir All rights reserved.

Introduction

A menopausal patient of 57 years with no particular medical history, had 7 months ago dysuria and a single episode of hematuria. Clinical examination revealed the presence of a fleshy mass of reddish color at the urethral meatus. Histological analysis concluded a leiomyoma of the urethra. The postoperative course was uneventful. To date there is no recurrence.



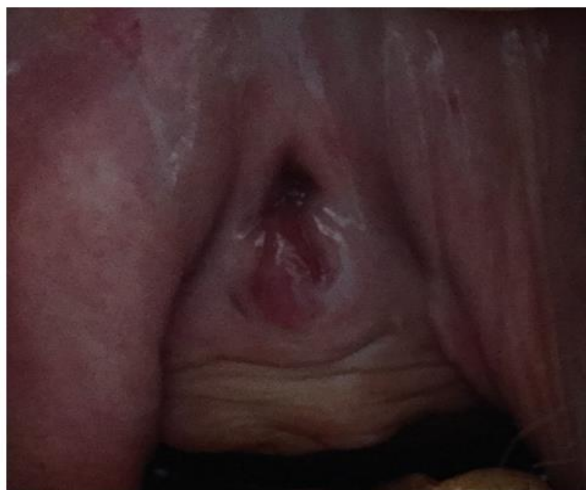

Figure. Leiomyoma of the Urethra