

Available online at www.elixirpublishers.com (Elixir International Journal)

# **Physiology and Anatomy**

Elixir Physio. & Anatomy 116 (2018) 50123-50123



# Cardiologist rational in front of Guidelines? : Giant Thrombus of the left atrium.

Salma Bellamqaddam and Noha Elouafi Mohammed IV Teatching hospital, Department of cardiology, Laboratory of Epidemiology, Clinical Research and Public Health, University Moahmmed I, Oujda Morocco.

#### ARTICLE INFO

# Article history:

Received: 31 December 2017; Received in revised form: 3 March 2018;

Accepted: 13 March 2018;

# Keywords

Cardiac Insufficiency, Mitral Stricture Pathways.

### **ABSTRACT**

This article describes the effect of cardiac insufficiency of the patient.

© 2018 Elixir All rights reserved.

#### **Observation:**

Y.A 68-year-old patient, hospitalized in emergency for uncomplicated cardiac insufficiency documented as mitral stricture pathways.



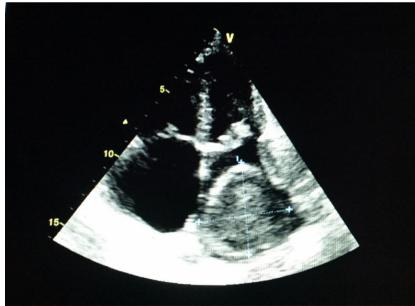

Four Section cavities on Hearth thoracic ultrasound showing a huge thrombus of the left atrium measuring (53 mm  $\times$  57 mm) complicating a mitral stenosis .

Tele: 00212661842602

E-mail address: salma.bellamqaddam@gmail.com